



IJSRM

INTERNATIONAL JOURNAL OF SCIENCE AND RESEARCH METHODOLOGY

An Official Publication of Human Journals



Human Journals

Research Article

April 2022 Vol.:21, Issue: 2

© All rights are reserved by Mostafa A.Fawzy et al.

The Effect of Alendronate Gel (1%) in Combination with Hydroxyapatite (HA) in the Regeneration of Periodontal Defects in Periodontitis Patients (Clinically and Radiographically)



Mostafa A.Fawzy*¹, Una M. El-Shinnawi², Islam M.Attia³

1. BDS, Clinical Demonstrator of Oral Medicine and Periodontology, Faculty of Dentistry, Delta University, Mansoura, Egypt.

2. Professor of Oral Medicine, Periodontology and Oral diagnosis, Faculty of Dentistry, Galala University, Cairo, Egypt.

3. Lecturer of Oral Medicine and Periodontology, Faculty of Dentistry, Mansoura University, Mansoura, Egypt.

Submitted: 22 March 2022

Accepted: 27 March 2022

Published: 30 April 2022



HUMAN JOURNALS

www.ijsrm.humanjournals.com

Keywords: Periodontal regeneration, vertical bone loss, Alendronate gel, Hydroxyapatite bone grafting material.

ABSTRACT

Objectives: The aim of the present study is to evaluate the effect of Alendronate gel (1%) in combination with Hydroxyapatite (HA) in the regeneration of periodontal defects in periodontitis patients (Clinically and Radiographically). **Patients and methods:** Forty patients diagnosed with stage III & grade B periodontitis with vertical bony defects and who showed radiographic bone loss ≥ 5 mm were selected from the periodontology and oral medicine department faculty of dentistry at Mansoura University. The patients were divided into four groups. Group (I) composed of ten patients treated with a combination of Alendronate gel (1%) with Hydroxyapatite bone graft (HA) with periodontal flap surgery. Group (II) was composed of ten patients treated with Alendronate gel (1%) alone with periodontal flap surgery, group (III) was composed of ten patients treated with Hydroxyapatite bone graft (HA) alone with periodontal flap surgery. Group (IV) is composed of ten patients treated by open flap debridement using a minimally invasive surgical technique. Clinical periodontal parameters (plaque index PI, gingival index GI, clinical probing depth PD, clinical attachment level CAL) were taken from each patient at baseline and 6 months after treatment. Periapical radiographs were taken for each patient to evaluate the radiographic bone level change before and after treatment. The radiographs were taken at baseline and 6 months from surgery. **Results:** Clinical periodontal parameters were significantly improved after treatment in all treatment groups compared to the baseline. Regarding the bone level, there was gain in the bone level after treatment in all treatment groups with significant improvement in group I (ALN gel 1% +HA). There was a statistically significant difference among the treatment groups between the baseline and after 6 months from surgery (p-value ≤ 0.05). **Conclusions:** The combination of Alendronate gel (1%) and Hydroxyapatite (HA) gave good results in the treatment outcomes as regards bone level and periodontal clinical parameters.

INTRODUCTION:

Periodontitis is an inflammatory disease of the supporting tissues of teeth caused by an array of microorganisms, resulting in progressive destruction of periodontal ligament and alveolar bone with pocket formation, recession, or both. (1) Intra-osseous periodontal defects are at a higher risk of disease progression when left untreated. (2)

Although periodontitis is initiated by bacterial colonization, host response plays an essential role in the breakdown of tissue and bone. (3) The prevention of bone loss associated with periodontitis through host-response modulation may be an effective adjuvant treatment associated with SRP. Thus, the use of anti-resorptive drugs may provide an effective alternative adjuvant therapy for periodontitis. (4) Hence, pharmacological agents, like bisphosphonates, which modulate host responses are being tested as treatment modalities for periodontal lesions. (5)

Alendronate (ALN), an amino bisphosphonate is a potent inhibitor of osteoclast-mediated bone resorption with no adverse effect on the mineralization of bone. (6) The effectiveness of ALN in reducing alveolar bone resorption after mucoperiosteal flap surgery has been demonstrated in various studies. (7)

Bisphosphonates play an important role in accelerating bone formation as it stimulates osteogenesis in conjunction with regenerative materials around osseous defects. (1) A variety of grafting materials have been used in bone grafting for the treatment of periodontal defects to obtain periodontal tissue regeneration. (8)

It has been shown that Hydroxyapatite (HA) bone grafts have excellent bone-conductive properties which permit the outgrowth of osteogenic cells from existing bone surfaces into adjacent bone graft material. (9) Due to the effectiveness of ALN in reducing alveolar bone resorption and due to the advantages of hydroxyapatite (HA) bone grafting material in guided tissue regeneration (GTR), it was worth using both materials in order to obtain better results in the treatment of periodontal defects.

Aim of the study: To evaluate the Effect of Alendronate gel (1%) in combination with Hydroxyapatite (HA) in the regeneration of periodontal defects in periodontitis patients (Clinically and Radiographically).

PATIENTS AND METHODS:

A total of forty patients with the following inclusion criteria: Patients of both sexes between 40 and 55 years old. Individuals with probing depth ≥ 5 mm. Individuals with clinical attachment loss ≥ 5 mm. Individuals with vertical bony defects. Smokers, pregnant women patients with systemic diseases, drug abusers, and uncontrolled diabetic patients were excluded from the study. The patients were diagnosed with stage III & grade B periodontitis and showed radiographic bone loss ≥ 5 mm. The patients were divided into four treatment groups.

Group (I): Included ten patients using Alendronate gel (1%) with Hydroxyapatite bone graft (HA) and mixed together and used as a bone grafting material for vertical bony defect regeneration during surgery.

Group (II): Included ten patients using Alendronate gel (1%) alone as a regenerative material for vertical bony defect regeneration during surgery.

Group (III): Included ten patients using Hydroxyapatite (HA) alone as an alloplastic bone substitute material for vertical bony defect regeneration during surgery.

Group (IV): Included ten patients, periodontal flap surgery was performed alone by minimally invasive surgical technique.

Before any surgical procedures Phase(I) periodontal therapy consisted of debridement, scaling, and root planning to remove all supragingival and subgingival deposits (plaque and calculus), and oral hygiene instructions were given to the patients in the form of teeth brushing, flossing, and chlorhexidine mouth wash. A clinical assessment of the situation after Phase I therapy was conducted to assess improvement in clinical signs and symptoms.

An aseptic field was required for all surgical procedures using povidone-iodine. Local anesthesia using 4% articaine with 1:100.000 epinephrines was applied for buccal infiltration injection of

1.5 ml and palatal infiltration injection of 0.3 ml. Inferior alveolar nerve block and Lingual nerve block were used for the mandibular posterior segment.

All surgical procedures were performed using a minimally invasive surgical technique. Blade number 15 was used to reach infrabony defects through horizontal or oblique incisions at the base of the buccal papilla. The flap was extended mesiodistally and was modified according to the defect geometry then the full-thickness buccal flap was elevated to evaluate the periodontal defect. The interdental tissues were separated from the underlying bone using a sharp microblade. The interdental tissue might be rolled on the palatal side with a full-thickness flap if the periodontal defects reached the palatal site.

All granulation tissues into the periodontal defect were removed using sharp micro scalers and curettes, then flushing of the defect with an ultrasonic scaler. Then different regenerative materials were applied and packed into the periodontal defects according to the different treatment groups. Group (I) was treated with a combination of Alendronate gel (1%) and Hydroxyapatite bone grafting material (HA). Group (II) was treated with Alendronate gel (1%) alone and group (III) was treated with HA alone. Group (IV) involved open flap debridement through a minimally invasive surgical technique. Then intimate wound closure was conducted and post-operative medications and instructions were given to the patients.

Analytical statistics:

Data management and statistical analysis were performed using the Statistical Package for Social Sciences (SPSS) version 24. Numerical data were summarized using means and standard deviations or medians and ranges. Data were explored for normality using Kolmogorov-Smirnov test and Shapiro-Wilk test.

Categorical data were summarized as percentages. Comparisons between the 4 groups with respect to normally distributed numeric variables were done using the ANOVA test followed by the Bonferroni post hoc test. None normally distributed numeric variables were compared by the Kruskal Wallis test. Comparison over time was done by paired t-test and its non-parametric analog Wilcoxon signed-rank test as appropriate.

All p-values are two-sided. P-values ≤ 0.05 were considered significant.

RESULTS:

In **Group I** (ALN 1% gel +HA) the mean value of plaque index (PI) at the baseline before surgery was 2.6 ± 0.5 , while after 6 months it was 0.6 ± 0.5 . The mean value of the gingival index (GI) at the baseline before surgery was 2.7 ± 0.7 , while after 6 months it was 0.8 ± 0.6 . The mean value of clinical probing depth (PD) at the baseline was 7.4 ± 1.1 , while after 6 months it was 5.2 ± 1.2 . The mean value of clinical attachment level (CAL) at the baseline before surgery was 7.5 ± 1.2 , while after 6 months it was 5.3 ± 1.3 . The mean value of the amount of bone gain in the group (I) was 2.2 ± 0.6 mm.

In **Group II** (ALN 1% gel) the mean value of plaque index (PI) at the baseline before surgery was 2.5 ± 0.5 , while after 6 months it was 0.9 ± 0.6 . The mean value of the gingival index (GI) at the baseline before surgery was 2.7 ± 0.5 , while after 6 months it was 0.9 ± 0.7 . The mean value of clinical probing depth (PD) at the baseline was 7.3 ± 0.9 , while after 6 months it was 5.3 ± 1 . The mean value of clinical attachment level (CAL) at the baseline before surgery was 7.4 ± 0.9 , while after 6 months it was 5.5 ± 0.8 . The mean value of the amount of bone gain in the group (II) was 1.7 ± 0.4 mm.

In **Group III** (HA) the mean value of plaque index (PI) at the baseline before surgery was 2.6 ± 0.5 , while after 6 months it was 1.0 ± 0.7 . The mean value of the gingival index (GI) at the baseline before surgery was 2.6 ± 0.5 , while after 6 months it was 0.8 ± 0.6 . The mean value of clinical probing depth (PD) at the baseline was 7.9 ± 0.9 , while after 6 months it was 6 ± 0.8 . The mean value of clinical attachment level (CAL) at the baseline before surgery was 8.1 ± 0.8 , while after 6 months it was 6.2 ± 0.9 . The mean value of the amount of bone gain in the group (III) was 1.9 ± 0.7 mm.

In **Group IV** (Minimally invasive surgical technique) the mean value of plaque index (PI) at the baseline before surgery was 2.7 ± 0.5 , while after 6 months it was 0.8 ± 0.7 . The mean value of the gingival index (GI) at the baseline before surgery was 2.7 ± 0.5 , while after 6 months it was 0.8 ± 0.8 . The mean value of clinical probing depth (PD) at the baseline was 7.5 ± 1.1 , while after 6 months it was 7 ± 1.1 . The mean value of clinical attachment level (CAL) at the baseline before surgery was 7.5 ± 0.9 , while after 6 months it was 6.9 ± 1.1 . The mean value of the amount of bone gain in the group (IV) was 0.7 ± 0.6 mm.

DISCUSSION

The goal of regenerative periodontal therapy is to restore the supporting structures of the periodontium that were damaged due to periodontitis. (10) Many treatment modalities have been used through the years to treat periodontal defects starting from non-surgical periodontal therapy to surgical periodontal therapy. Later on, guided tissue regeneration has been adopted and biologic mediators and barrier membranes have been incorporated into the process. (11)

The purpose of the present study is to evaluate clinically and radiographically the effect of Alendronate gel (1%) in combination with Hydroxyapatite (HA) in the treatment of vertical bone loss in periodontitis patients. Due to the effectiveness of ALN in reducing alveolar bone resorption and due to the advantages of hydroxyapatite (HA) bone grafting material which is an important factor for an osteoinductive property and acts as a scaffold on which the new bone grew in guided tissue regeneration (GTR). There were no adverse reactions or any risk associated with the study and the patients reported little post-operative pain and discomfort which was controlled with analgesics and anti-inflammatory drugs that were prescribed to them.

Our study bone level showed a significant increase after 6 months as compared to the baseline in Group I [table 1] .that could be due to the superior osteoinductivity as well as osteoconductivity with better new bone formation within both materials ALN gel (1%) and HA (12). The properties of ALN gel (1%) gave that combination perfect remodeling behavior and resorption time to be replaced with the host bone. These results came in agreement with **Rohini Naineni, Vishali Ravi**(13) who studied the effect of Alendronate with Bone Substitute in Surgical Therapy of Periodontal Intra-Osseous Defects.

Bone level showed a significant increase after 6 months as compared to the baseline in Group II [table5]. This could be related also to the inhibition of resorptive activity is thought to produce a shift in bone turnover equilibrium to more osteoblastic activity. (14) This was consistent with **Öz UC, Toptaş M, K et. al**(15) who showed enhancement of bone regeneration activity after application of Alendronate gel in bony defects. Also bone level showed a significant increase after 6 months as compared to the baseline in Group III [table5]. This could be due to the structure of HA is an important factor for an osteoinductive property and act as a scaffold on which the new bone grew. This was in agreement with **Kattimani VS, Franceschini Neto F** (16,

17) who tested the repair of bony defects using HA and showed improved results. Regarding group IV there was a limited improvement in the bone level after 6 months as compared to the baseline [table5]. This was in agreement with **Ortiz et al.** (18)who used minimal flap to correct periodontal bony defects and showed questionable results regarding bone level gain.

CONCLUSION

Based on the results of the study it can be concluded that: The use of Alendronate gel (1%) mixed with Hydroxyapatite (HA)bone graft was found to be effective in stimulation of new bone formation for regeneration of vertical bony defect. The application of Alendronate gel (1%) alone as a regenerative material in vertical bony defect gave a marked improvement in bone level gain and periodontal clinical parameters. Although Hydroxyapatite (HA) showed good results in regard to improving the bone level and periodontal clinical parameters, it was not as effective as when it was applied in combination with Alendronate gel (1%).

Table (1): Mean, Standard deviation, median, and range of Plaque index at the baseline and after 6 months

Plaque index					
	Baseline		6 Months		
	Mean ±SD	Median(Range)	Mean ±SD	Median(Range)	p value1
Group I	2.6±0.5	3.0(2-3)	0.6±0.5	1.0(0-1)	0.003
Group II	2.5±0.5	2.5(2-3)	0.9±0.6	1.0(0-2)	0.004
Group III	2.6±0.5	3.0(2-3)	1.0±0.7	1.0(0-2)	0.004
Group IV	2.7±0.5	3.0(2-3)	0.8±0.7	1.0(0-2)	0.004
p value 2	0.846		0.550		

SD: standard deviation, $p \leq 0.05$ is significant, p-value 1 for comparing baseline with 6 months (overtime) in every single group done by Wilcoxon signed-rank test, p value2: for comparing between groups at different time points done by Kruskal Wallis test.

Table (2): Mean, Standard deviation, median, and range of gingival index at the baseline and after 6 months

Gingival Index					
	Baseline		6 Months		p value1
	Mean ±SD	Median(Range)	Mean ±SD	Median(Range)	
Group I	2.7±0.7	3.0(1-3)	0.8±0.6	1.0(0-2)	0.004
Group II	2.7±0.5	3.0(2-3)	0.9±0.7	1.0(0-2)	0.004
Group III	2.6±0.5	3.0(2-3)	0.8±0.6	1.0(0-2)	0.004
Group IV	2.7±0.5	3.0(2-3)	0.8±0.8	1.0(0-2)	0.004
p value 2	0.841		0.985		

SD: standard deviation, $p \leq 0.05$ is significant, p-value 1 for comparing baseline with 6 months (overtime) in every single group done by Wilcoxon signed-rank test, p value2: for comparing between groups at different time points done by Kruskal Wallis test.

Table (3): Mean, Standard deviation of Probing depth in the studied groups

Periodontal Probing Depth (mm)					
	Baseline		6 Months		p value1
	Mean	SD	Mean	SD	
Group I	7.4	1.1	5.2 ^a	1.2	<0.001
Group II	7.3	0.9	5.3 ^b	1.0	<0.001
Group III	7.9	0.9	6.0 ^c	0.8	<0.001
Group IV	7.5	1.0	7.0 ^{a-b-c}	1.1	0.001
p value2	0.611		0.002		

SD: standard deviation, $p \leq 0.05$ is significant p-value 1 for comparing baseline with 6 months (overtime) in every single group done by paired t-test, p value2: for comparing between groups at different time points done by ANOVA test followed by Bonferroni post hoc test, similar letters are statistically significant.

Table (4): Mean, Standard deviation of Clinical Attachment Level in the studied groups at baseline and after 6 months

Clinical Attachment Level (mm)					
	Baseline		6 Months		p value1
	Mean	SD	Mean	SD	
Group I	7.5	1.2	5.3 ^a	1.3	<0.001
Group II	7.4	0.9	5.5 ^b	0.8	<0.001
Group III	8.1	0.8	6.2	0.9	<0.001
Group IV	7.5	0.9	6.9 ^{a-b}	1.1	0.009
p value2	0.477		0.004		

SD: standard deviation, $p \leq 0.05$ is significant p-value 1 for comparing baseline with 6 months (overtime) in every single group done by paired t-test, p value2: for comparing between groups at different time points done by ANOVA test followed by Bonferroni post hoc test, similar letters are statistically significant.

Table (5): Mean, Standard deviation of bone gain Level in the studied groups

	Group I		Group II		Group III		Group IV		P value
	Mean	SD	Mean	SD	Mean	SD	Mean	SD	
BG	2.2 ^a	0.6	1.7 ^b	0.4	1.9 ^c	0.7	0.7 ^{a-b-c}	0.6	<0.001

SD: standard deviation, $p \leq 0.05$ is statistically significant, similar letters are statistically significant, analysis was done by one way ANOVA followed by Bonferroni post hoc test, similar letters are statistically significant.

Case of Group(I)



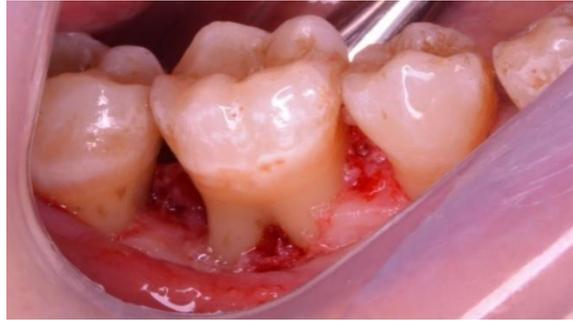

Fig.1. showed infra bony defect related to the distal surface of the lower right first molar of the patient.



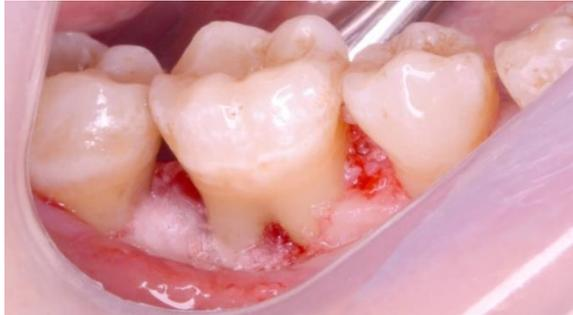

Fig.2. showed bone graft material (ALN gel(1%)+HA) into the periodontal bony defect

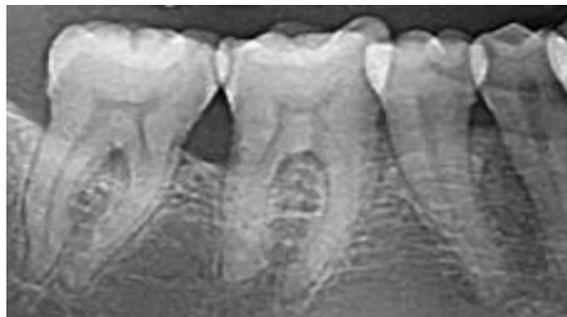

Fig.3. the periapical radiograph showed the bone loss at the baseline before the treatment.



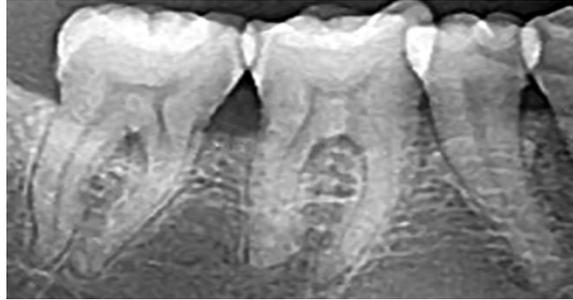

Fig.4. the periapical radiograph showed the bone gain after 6 months after treatment.

Case of Group (II)



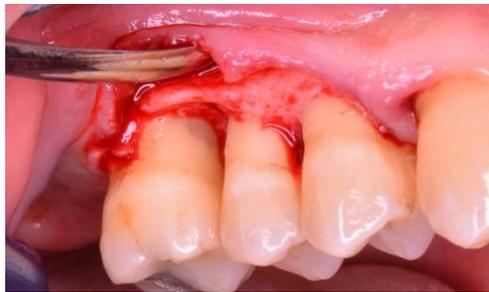

Fig.5. showed infra bony defect related to the mesial surface of the upper right first molar of the patient.



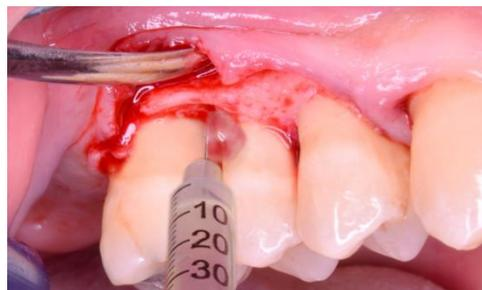

Fig.6. showed the application of ALN gel(1%) into the periodontal bony defect



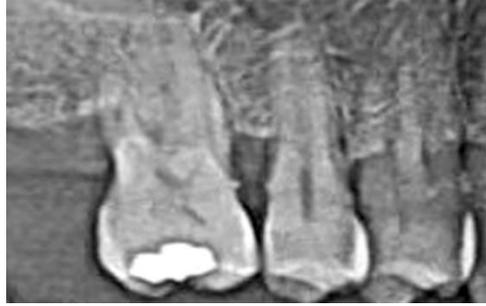

Fig.7. the periapical radiograph showed the bone loss at the baseline before the treatment.



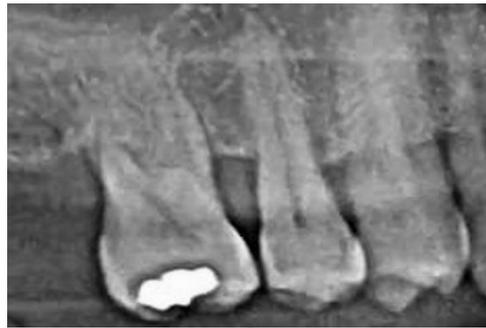

Fig.8. the periapical radiograph showed the bone gain after 6 months after treatment.

Case of Group (III)



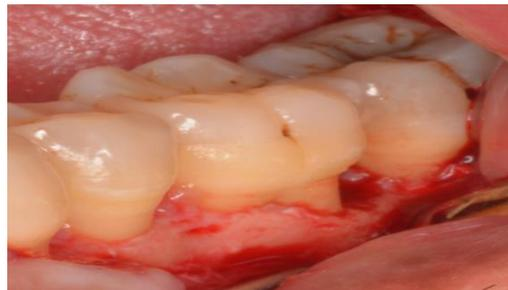

Fig.9. showed infra bony defect related to the distal surface of the lower left first molar of the patient.



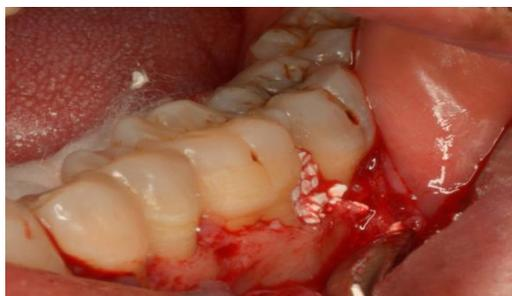

Fig.10. showed (HA) bone graft material into the periodontal bony defect



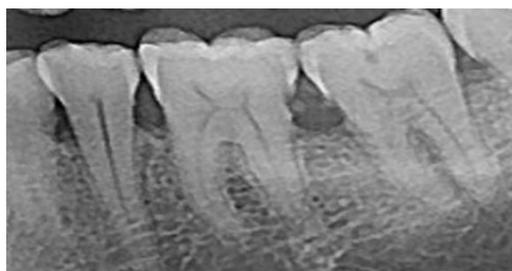

Fig.11. the periapical radiograph showed the bone loss at the baseline before the treatment.



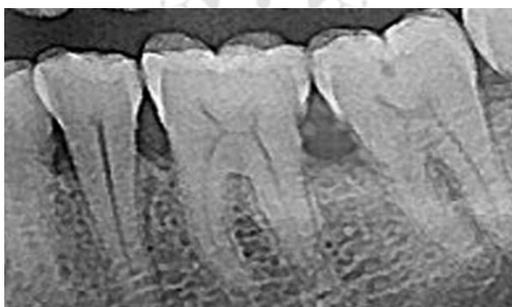

Fig.12. the periapical radiograph showed the bone gain after 6 months after treatment.

Case of Group (IV)



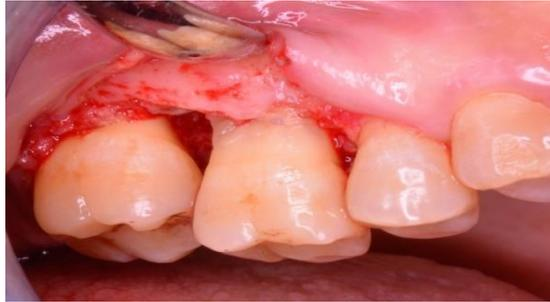

Fig.13. showed infra bony defect related to the distal surface of the upper right first molar of the patient.



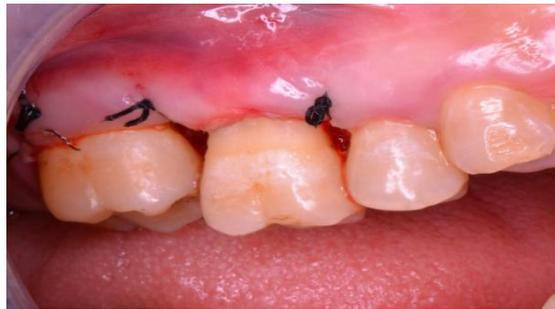

Fig.14. showed simple interrupted sutures of the upper right side of the patient.



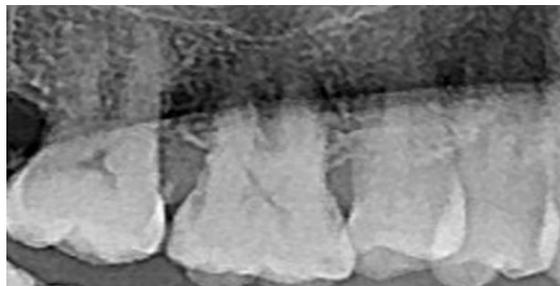

Fig.15. the periapical radiograph showed the bone loss at the baseline before the treatment.



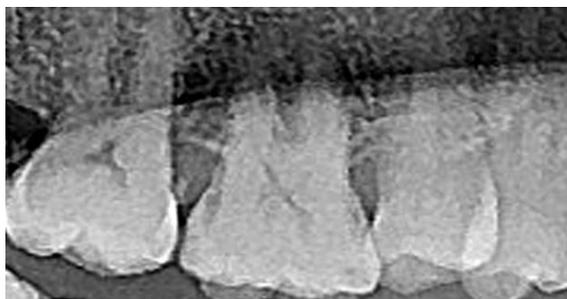

Fig.16. the periapical radiograph showed the bone gain after 6 months after treatment.

REFERENCES:

1. Tenenbaum HC, Shelemay A, Girard B, Zohar R, Fritz PC. Bisphosphonates and periodontics: potential applications for regulation of bone mass in the periodontium and other therapeutic/diagnostic uses. *Journal of periodontology*. 2002;73(7):813-22.
2. Papapanou PN, Wennström JL. The angular bony defect is an indicator of further alveolar bone loss. *Journal of clinical periodontology*. 1991;18(5):317-22.
3. Graves D. Cytokines that promote periodontal tissue destruction. *Journal of periodontology*. 2008;79:1585-91.
4. Tani-Ishii N, Minamida G, Saitoh D, Chieda K, Omuro H, Sugaya A, et al. Inhibitory effects of incadronate on the progression of rat experimental periodontitis by *Porphyromonas gingivalis* infection. *Journal of periodontology*. 2003;74(5):603-9.
5. Weinreb M, Quartuccio H, Seedor J, Aufdemorte T, Brunsvold M, Chaves E, et al. Histomorphometrical analysis of the effects of the bisphosphonate alendronate on the bone loss caused by experimental periodontitis in monkeys. *Journal of periodontal research*. 1994;29(1):35-40.
6. Altundal H, Gursoy B. The influence of alendronate on bone formation after autogenous free bone grafting in rats. *Oral Surgery, Oral Medicine, Oral Pathology, Oral Radiology, and Endodontology*. 2005;99(3):285-91.
7. Yaffe A, Fine N, Alt I, Binderman I. The effect of bisphosphonate on alveolar bone resorption following mucoperiosteal flap surgery in the mandible of rats. *Journal of Periodontology*. 1995;66(11):999-1003.
8. Reynolds MA, Aichelmann-Reidy ME, Branch-Mays GL, Gunsolley JC. The efficacy of bone replacement grafts in the treatment of periodontal osseous defects. A systematic review. *Annals of periodontology*. 2003;8(1):227-65.
9. Stahl S, Froum S. Histologic and clinical responses to porous hydroxylapatite implants in human periodontal defects. *Journal of periodontology*. 1987;58(10):689-95.
10. Sultan N, Jafri Z, Sawai M, Bhardwaj A. Minimally invasive periodontal therapy. *Journal of Oral Biology and Craniofacial Research*. 2020;10(2):161-165.
11. Solakoglu Ö, Heydecke G, Amiri N, Anitua E. The use of Plasma Rich in Growth Factors (PRGF) in Guided Tissue Regeneration and Guided Bone Regeneration. A review of histological, immunohistochemical, histomorphometrical, radiological, and clinical results in humans. *Annals of Anatomy-Anatomischer Anzeiger*. 2020:151528.
12. Tamai N, Myoui A, Tomita T, Nakase T, Tanaka J, Ochi T, et al. Novel hydroxyapatite ceramics with an interconnective porous structure exhibit superior osteoconduction in vivo. *Journal of Biomedical Materials Research: An Official Journal of The Society for Biomaterials and The Japanese Society for Biomaterials*. 2002;59(1):110-7.
13. Naineni R, Ravi V, Subbaraya DK, Prasanna JS, Panthula VR, Koduganti RR. Effect of alendronate with β -TCP bone substitute in surgical therapy of periodontal intra-Osseous defects: A randomized controlled clinical trial. *Journal of Clinical and Diagnostic Research: JCDR*. 2016;10(8): ZC113.

14. Srisubut S, Teerakapong A, Vattraphodes T, Taweechaisupapong S. Effect of local delivery of alendronate on bone formation in bioactive glass grafting in rats. *Oral Surgery, Oral Medicine, Oral Pathology, Oral Radiology, and Endodontology*. 2007;104(4):e11-e6.
15. Öz UC, Toptaş M, Küçükürkmen B, Devrim B, Saka OM, Deveci MS, et al. Guided bone regeneration by the development of alendronate sodium loaded in-situ gel and membrane formulations. *European Journal of Pharmaceutical Sciences*. 2020;155:105.
16. Franceschini Neto F, Oliveira RdS, Lopes APA, Silva CEXdSRd. Evaluation of Bone Repair in the Mandible of Rabbits Using Biphasic Calcium Phosphate Micro-Macroporous Hydroxyapatite Bioceramics and Beta-Tricalcium Phosphate. *Pesquisa Brasileira em Odontopediatria e Clínica Integrada*. 2019;19:98.
17. Kattimani VS, Prathigudupu RS, Jairaj A, Khader MA, Rajeev K, Khader AA. Role of Synthetic Hydroxyapatite—In Socket Preservation: A Systematic Review and Meta-analysis. *The Journal of Contemporary Dental Practice*. 2019;20(8):988.
18. Ortiz Ruiz AJ, Caffesse RG. Periodontal reconstructive surgery of deep intraosseous defects using an apical approach. Non-incised papillae surgical approach (NIPSA): A retrospective cohort study. 2019;22:349.

